

Diabetic Foot Wound

PATIENT INFORMATION:

68-year old male

WOUND HISTORY:

Trauma to dorsal foot from door.

DIMENSIONS:

Prior to SNAP™ Therapy, the wound measured 70mm x 54mm with a depth of 4mm without undermining.

COMORBIDITIES:

Diabetes Mellitus, Smoker, Peripheral Vascular Disease, Coronary Artery Disease, COPD, Hypertension, Hyperlipidemia.

SNAP™ THERAPY TREATMENT:

The patient was treated with SNAP™ Therapy for 3 weeks until full granulation of the wound bed was achieved. Then SNAP™ Therapy was used in conjunction with a cellular tissue product for an additional 5 weeks.

OUTCOME:

Wound closure was achieved at 9 weeks post-initiation of SNAP™ Therapy.



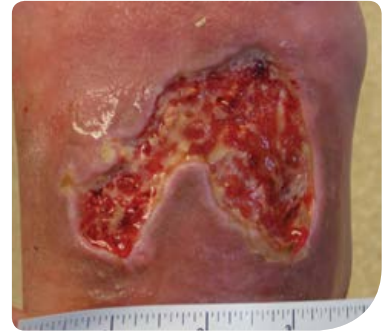

Start of SNAP™ Therapy



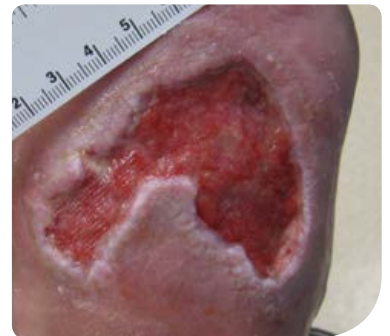

Week 2



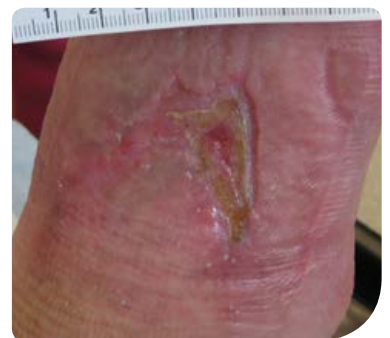

Week 8

SMART FOR CLINICIANS

SMART FOR PATIENTS

SMART FOR FACILITIES