

Refractory Venous Ulcer in an Immunosuppressed Patient

PATIENT INFORMATION:

88-year old female

WOUND HISTORY:

Diabetic/Venous Stasis Ulcer present for over one year without wound closure despite over one year of treatment in wound care center with compression and multiple modern dressings/therapies including topical REGRANEX® Gel.

DIMENSIONS:

Two wounds were present. Prior to SNAP™ Therapy, one wound measured 47mm x 22mm, with a depth of 3mm. The second wound measured 9mm x 14mm, with a depth of 2mm.

COMORBIDITIES:

Diabetes Mellitus, Peripheral Artery Disease, Rheumatoid Arthritis, Venous Insufficiency, Hypertension, Asthma, Prednisone Use.

SNAP™ THERAPY TREATMENT:

The patient was treated with SNAP™ Therapy for 11 weeks.

OUTCOME:

Wound closure at 12 weeks post-initiation of SNAP™ Therapy



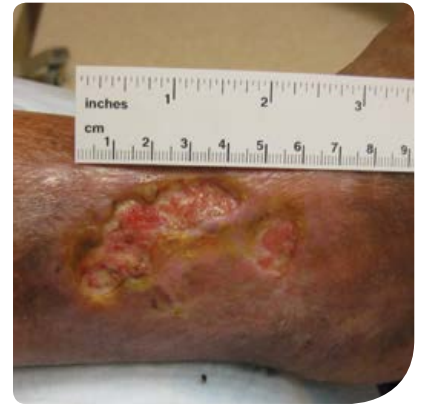

Start of SNAP™ Therapy



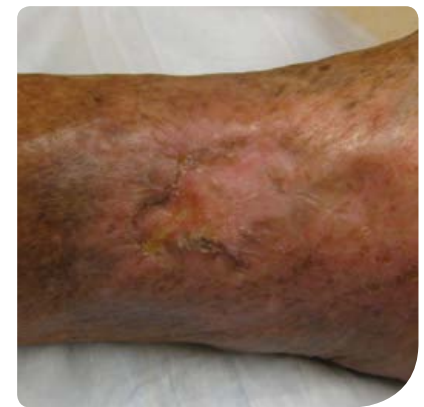

Week 12

SMART FOR CLINICIANS

SMART FOR PATIENTS

SMART FOR FACILITIES